

EARLY CHILDHOOD CARIES PHOTO GUIDE

(see over page for referral definitions)

LIFT THE LIP

Severe ECC
 Chronic and acute infections: abscess, fistulas, gross decay
 (Row 1)



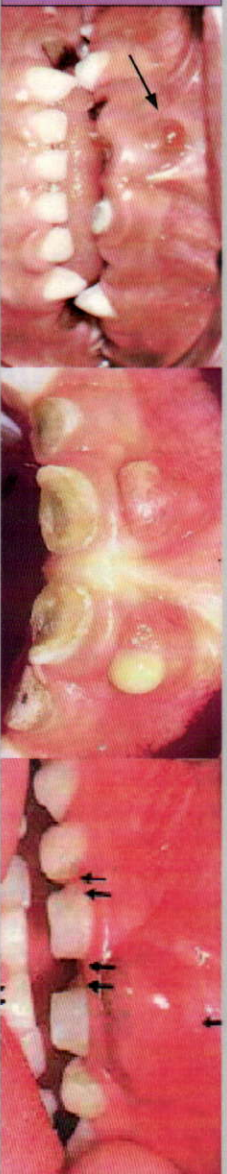

Early carious lesions
 Enamel collapse: caries in dentine
 (Row 2)



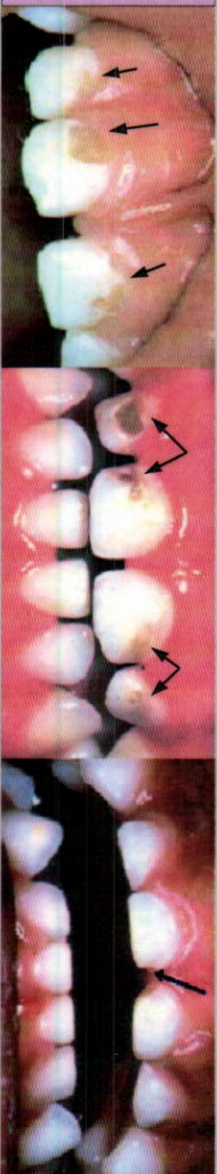

White spot lesion
 Early signs of enamel demineralisation due to acid attack on the teeth.
 (Row 3)



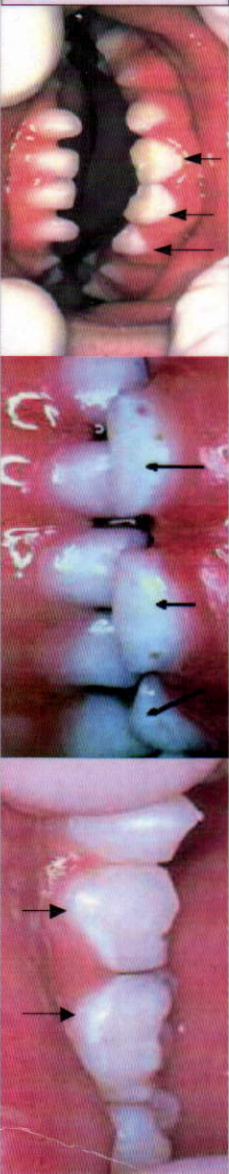

LOOK INSIDE

Cavities in deciduous molars
 Interproximal caries and pit and fissure caries
 (Row 4)

